

Original Article

Impacts of *Phyllanthus niruri* extract on biomarker levels, macrophage count, and lesion area in an endometriotic rat model

Eka T. Wulandari^{1,6*}, Soetrisno Soetrisno^{1,2}, Bambang Purwanto^{1,3}, Reviono Reviono^{1,4}, Brian Wasita^{1,5} and Abdurrahman Laqif^{1,2}

¹Doctoral Program of medical Science, Faculty of Medicine, Universitas Sebelas Maret, Surakarta, Indonesia; ²Departement of Obstetrics and Gynecology, Faculty of Medicine, Universitas Sebelas Maret, Surakarta, Indonesia; ³Departement of Internal Medicine, Faculty of Medicine, Universitas Sebelas Maret, Surakarta, Indonesia; ⁴Departement of Pulmonology and Respiratory medicine, Faculty of Medicine, Universitas Sebelas Maret, Surakarta, Indonesia; ⁵Departement of Anatomical Pathology, Faculty of Medicine, Universitas Sebelas Maret, Surakarta, Indonesia; ⁶ Midwifery Study program, Faculty of Health Science, Aisyah University, Pringsewu, Lampung, Indonesia;

*Corresponding author: ekatriwulandari@student.uns.ac.id

Abstract

Endometriosis is a gynecological disorder characterized by chronic inflammation, anatomical changes, prolonged pain, and infertility. On the other hand, *Phyllanthus niruri* is recognized for its pharmacological effects which might be beneficial in managing endometriosis. The aim of the study was to investigate the pharmacological effects of *P. niruri* as a potential therapy for endometriosis by using an animal model. Endometriosis was induced in female rats (*Rattus norvegicus*) by suturing a 0.5 cm² flap from the uterine horn to the peritoneal cavity. Changes of serum interleukin 1 β (IL-1 β), malondialdehyde (MDA), and matrix metalloproteinase 9 (MMP-9), before and after the treatment, were analyzed using enzyme-linked immunosorbent assay. Hematoxylin and eosin staining were used to evaluate lesion size and macrophage quantity. The results suggested that the *P. niruri* extract with a dose of 196 mg/200 g body weight (BW) could significantly attenuate serum IL-1 β ($p=0.004$), MMP-9 ($p=0.021$), and MDA ($p=0.021$). Rats receiving the *P. niruri* extract (196 mg/200 g BW) had significantly higher macrophage counts ($p=0.003$), but similar lesion area ($p=0.093$) as compared with negative control. In conclusion, *P. niruri* demonstrated promising therapeutical effects on endometriosis by modulating IL-1 β , MDA, and MMP-9 levels, although the effect was not pronounced on macrophage counts and lesion area.

Keywords: Endometriosis, *Phyllanthus niruri*, Inflammation marker, oksidative stress, rat model

Introduction

Endometriosis is a gynecological disorder defined as an inflammatory condition characterized by the presence of tissue lesions resembling the endometrium located outside the uterine cavity [1]. Endometriosis causes chronic inflammation, resulting in anatomical changes such as scar tissue formation and adhesions, prolonged pain, and infertility. The incidence of endometriosis is estimated to be 10-15% in women of reproductive age and it is identified in approximately 30% of women who seek medical attention due to infertility issues [2]. The definitive cause of endometriosis remains unknown, despite various hypotheses have been proposed. Chronic inflammation is one of the pathogenic factors in endometriosis. The inflammatory cascade leads to the upregulation of various inflammatory factors, including metalloproteinases, prostaglandins, chemokines, and cytokines. Macrophages are believed to have a significant role in immunosurveillance within the peritoneal microenvironment in endometriosis [3].



Macrophages are supposed to clear the peritoneal cavity of endometrial cells. However, in endometriosis, macrophages increase the proliferation of endometrial cells by secreting growth factors and cytokines [3]. Further, the macrophages activation consequently produces reactive oxygen species (ROS) in the peritoneal fluid, significantly contributing to the development of endometriosis [4].

The expression of IL-1 β has been widely associated with endometriosis. IL-1 β is a pro-inflammatory cytokine produced by macrophages that stimulates endometriosis cells to produce several cytokines and growth factors, which play crucial roles in adhesion, growth, invasion, inflammation, and angiogenesis in endometrial tissue [5]. Matrix metalloproteinases (MMPs) can degrade the extracellular matrix and are vital to endometrial adhesion and angiogenesis [6]. The formation of new blood vessels (angiogenesis) is necessary for endometriosis tissue to supply lesion formation or maintenance [7]. Among the various MMPs, Matrix Metalloproteinase-9 (MMP-9) has been particularly associated with the development of diseases characterized by abnormal angiogenesis, such as tumors and breast cancer [8]. Thus, targeting MMP-9 in endometriosis presents a promising therapeutic approach by potentially reducing the invasiveness of endometrial cells and limiting angiogenesis, thereby inhibiting the development and maintenance of endometriotic lesions.

In developing the therapeutic modality for this disease, researchers have investigated natural compounds from various sources with known pharmacological effects. In several studies, *Phyllanthus niruri* has been reported to have various pharmacological effects such as antiviral, antibacterial, antioxidant, anti-inflammatory, and immunomodulatory properties [9]. In a recent study, the immunomodulatory effects of *P. niruri* extract were evaluated, demonstrating its potential as a complementary therapy by normalizing immune responses such as natural killer cells, Th1 cells, and regulatory T cells in a 7,12-dimethylbenz[a]anthracene (DMBA)-induced breast cancer mouse model [10]. In addition, *P. niruri* was found to help preserve near-normal kidney function and prevent histopathological changes by reducing oxidative stress, inflammation, fibrosis, and apoptosis [11]. This study is the first to investigate the pharmacological effects of *P. niruri* on endometriosis using a multi-pathway approach. The aim of this study was to evaluate the potential of *P. niruri* in treating endometriosis. It is worth noting that the assessment of endometriosis treatment cannot be approached through a single pathological pathway. Therefore, this study investigated the effects of *Phyllanthus niruri* in terms of antioxidant, anti-inflammatory, immunomodulatory, and anti-angiogenesis activities as observed through relevant biomarkers and histopathological analysis.

Methods

Study design

This study is an experimental laboratory study with randomized, controlled trial, pre-test, and post-test design. The sample consisted of 40 female Wistar rats (*Rattus norvegicus*). The sample size was determined a priori using G Power software application. After a 10-day acclimatization period, the rats were divided into five groups, each consisting of 8 rats: Normal (normal rats without any additional treatment), PN 196 (endometriosis group treated with *P. niruri* extract 196 mg/200 g body weight [BW]), PN 392 (endometriosis group treated with *P. niruri* extract 392 mg/200 g BW), Dismeno (endometriosis group treated with *Phaleria macrocarpa* with trade name Dismeno 5.4 mg/200 g BW, in accordance with the Indonesian herbal standard treatment for endometriosis), and negative control (endometriosis group without any additional treatment). Laparotomy was performed on groups PN 196, PN 392, Dismeno, and negative control to obtain an endometriosis model, followed by a 30-day observation period. On day 30, blood samples were collected for pre-treatment analysis of MDA, MMP-9, and IL-1 β levels. Treatment using the plant extract was carried out on day 31 and 14 days onward. On day 46, the rats were euthanized, and spleen and blood samples were collected. The levels of MDA, MMP-9, and IL-1 β were measured using enzyme-linked immunosorbent assay (ELISA) kits from the Bioassay Technology laboratory (BT lab) in China; the detailed ELISA kits' brand numbers were Rat IL-1 β ELISA kit (Cat. no E0119Ra 1), Rat MDA Assay Kit. (Cat. no E0156Ra) and Rat MMP-9 Assay Kit (Cat. No E0321Ra), and lesion size and macrophage quantity were evaluated using histopathological analysis with hematoxylin and eosin (HE) staining. The research was conducted at the Integrated Research and Testing Laboratory (LPPT) of Universitas Gadjah Mada, Yogyakarta, from February to June 2023.

Plant material and extract preparation

The 60% ethanol extract of *P. niruri* was obtained from the Center for Research and Development of Medicinal Plants and Traditional Medicine (BPTOOT), Tawangmangu, Indonesia. The

extraction process of *P. niruri* used the maceration method with 60% ethanol solvent. The *P. niruri* extraction process involved several steps. First, the *P. niruri* raw material was ground into a fine powder. Next, the powdered material was placed into an Erlenmeyer flask and mixed with a 60% ethanol solvent. The mixture was then vigorously shaken for 2-3 hours. Following this, the maceration process took place, during which the mixture was soaked and covered with aluminum foil for 24 hours. Finally, the mixture underwent filtration to separate the liquid from the solid components. The resulting filtrate represented a concentrated extract devoid of any solvent residue.

Animal care and treatment

A model of autologous endometriosis was developed using female Wistar rats, sourced from the Laboratory of Integrated Research and Testing (LPPT) at Universitas Gadjah Mada. A total 40 female Wistar rats (*Rattus norvegicus*) aged 6-12 weeks, and weighing between 150 and 200 grams were used. The inclusion criteria required the animal to have a normal estrous cycle of 4-7 days and to be in healthy condition, characterized by the absence of fur loss, clear eyes, and active moment. The rats were acclimatized for 10 days and divided into five groups and accommodated in standard cages with four rats per cage, considering their natural physiological and behavioral requirements. Any signs of illness or infection during the adaption periode led to exclusion from the study. The procedure for establishing the endometriosis model followed the protocol outlined by Amaral et al, where endometriosis was induced by suturing a 0.5 cm² flap from the uterine horn to the peritoneal cavity [12]. This procedure begins with anesthesia using pentobarbital sodium at a dose of 50 mg/kg BW intramuscularly. Subsequently, aseptic, and antiseptic procedures are performed in the rat's abdomen to maintain cleanliness. A 4 cm-long midline incision was made below the center of the abdomen, and the bleeding was carefully controlled. The bicornuate uterus was identified, and a 0.5 x 0.5 cm resection of the rat's uterus was performed against the endometrium and the serosal side. The rat's uterus was stitched to the right anterior peritoneum along a 3 cm line, with an incision facing the endometrial side towards the peritoneum. After ensuring there was no bleeding, the abdominal wall was closed with a single layer of PGA suture number 2. The reoperation was conducted one month after the initial procedure to confirm the success of the endometriosis model, as indicated by the presence of an endometrial gland under histopathological observations.

Treatment procedure

The preparation of the therapeutic solution was carried out by dissolving *P. niruri* extract in Na-carboxymethyl cellulose and adding distilled water. The endometriosis rats were then given the solution for 14 days, with doses of 196 mg of *P. niruri* extract per 200 g BW for Group PN196, 392 mg of *P. niruri* extract per 200 g BW for Group PN392, and Dismeno was administered at a dose of 5.4 mg per 200 g BW for Group Dismeno. The solution was administered orally once daily as single dose using a nasogastric tube. The allocation of rats to different groups was performed by technician who was blinded to the specific treatments. The researchers conducting the treatments were also blinded to group allocations.

Rat dissection and spleen extraction

On day 46, all groups of rats were sacrificed by cervical dislocation and subsequently dissected. The rats were placed on a surgical board for abdominal dissection, and their spleens were harvested. Each spleen was fixed using formalin, then dehydrated with graded alcohol and cut into small pieces suitable for embedding in paraffin blocks for Hematoxylin-eosin (HE) staining. The researchers performing outcome assessments were blinded to group allocations.

Measurement of biomarker

The enzyme-linked immunosorbent assay (ELISA) method was used to measure the levels of MDA, MMP-9, and IL-1 β . All reagents, standards, and serum samples were left to reach room temperature. Strips were inserted into the frame, with unused strips stored at 2-8°C. The standard solution (50 μ L) and the serum sample (40 μ L) were added to their designated wells. Into the sample wells, 10 μ L of the marker (IL-1 β , MMP-9, or MDA) was added. Rat antibody and streptavidin-HRP (50 μ L) was subsequently added to the sample and standard wells. The mixture

was well-mixed, covered, and incubated for 60 minutes at 37°C. The cover was removed, and the plate was washed five times with 300 µL of wash buffer, soaking each well for 30 seconds to 1 minute. The plate was dried with absorbent material. Thereafter, substrate solution A (50 µL) was added, followed by substrate solution B (50 µL) into each well. The plate was then covered and incubated for 10 minutes at 37°C in the dark. Stop solution (50 µL) was added to each well, changing the color from blue to yellow. The optical density was measured at 450 nm using a microplate reader.

Number of macrophages

Preparations are made and stained with hematoxylin and eosin (HE) according to standard protocols to count the number of macrophages. The preparations were placed on microscope slides, and macrophage cells were identified under a microscope based on their characteristic morphology in the HE-stained preparations. The number of macrophages was counted using a microscope with a magnification of 400x in five fields of view. Desired images are captured by pressing caps and rec, using the ToupLite application for photo capture. The number of macrophages was calculated using the image roster application program. The count results were recorded, and the average number of macrophages from the five fields of view was calculated for further analysis.

Determination of endometriosis lesion area

In the histological examination of the lesion area, the first step is to connect the computer to the microscope and run the image roster program. The preparation was placed under the microscope's objective lens, and desired images were captured using the ToupLite application, then saved in JPG format.

Statistical analysis

The normality of the data will be tested using the Shapiro-Wilk test because the sample size is below 50. Data was considered normally distributed if the p -value > 0.05 . If the data is normally distributed, analysis of IL-1 β , MMP 9, MDA, number of macrophages, and lesion area will be conducted using one-way ANOVA followed by a post hoc least significant difference (LSD) test. If the result of the normality test indicates a non-normal distribution, the Kruskal-Wallis's test will be employed, followed by the Mann-Whitney post hoc test to observe differences between groups. The significance level used is $\alpha = 0.05$. The analysis will be performed using the Statistical Program for Social Studies (SPSS) software version 27 for Windows.

Results

Effect of *P. niruri* therapy on IL-1 β levels

The changes of IL-1 β levels before and after the treatment are presented in **Table 1**. The decrease of IL-1 β levels post-treatment was not statistically significant across all groups ($p > 0.05$). However, when compared between groups, we found a significantly lower level of IL-1 β in Group PN 196 as compared to negative control group ($p = 0.007$) after the treatment. Similarly, Group Dismeno had a significantly lower IL-1 β level than that of the negative control group ($p = 0.004$).

Table 1. Effects of the *P. niruri* therapy on IL-1 β , MDA, and MMP-9 levels

Biomarker	Before	After	Before-after p -value ^a	Between groups p -value ^c
IL-1 β (Nmol/mL)				
Normal	7.52 \pm 0.26	7.49 \pm 0.46	0.861	0.236 ^d
Negative control	7.68 \pm 0.49	7.87 \pm 0.53	0.150 ^b	Ref.
PN 196	7.21 \pm 0.54	6.89 \pm 0.55	0.186	0.004 [*]
PN 392	7.77 \pm 0.34	7.53 \pm 0.50	0.385	0.172 ^d
Dismeno	7.33 \pm 1.27	6.96 \pm 0.99	0.153	0.007 [*]
MDA (Nmol/mL)				
Normal	1.01 \pm 0.07	1.03 \pm 0.08	0.742	0.021 ^{*d}
Negative control	1.09 \pm 0.18	1.16 \pm 0.19 ^c	0.021 ^b	Ref.

PN 196	1.05 ± 0.77	0.94 ± 0.12	0.065	0.021 ^{*d}
PN 392	1.02 ± 0.68	0.96 ± 0.04	0.033	0.012 ^{*d}
Dismeno	1.10 ± 0.21	1.09 ± 0.22 ^c	0.940	0.834 ^d
MMP-9 (Nmol/mL)				
Normal	1.19 ± 0.24	1.15 ± 0.40	0.018	0.040 ^{*d}
Negative control	1.15 ± 0.17	1.24 ± 0.15	0.012 ^b	Ref.
PN 196	1.14 ± 0.06	1.08 ± 0.11	0.032	0.021 ^{*d}
PN 392	1.15 ± 0.05	1.11 ± 0.03	0.102	0.012 ^{*d}
Dismeno	1.16 ± 0.25	1.09 ± 0.17	0.404	0.074 ^d

Data are presented as mean±SD (n=8).

^aOtherwise stated, *p*-value was calculated from paired sample t-test; ^bWilcoxon.

^cOtherwise stated, *p*-value was calculated from Mann-Whitney; ^dLSD.

Effect of PN therapy on MDA levels and MMP-9 levels

The changes of MDA and MMP-9 levels, before and after treatment, are presented in **Table 1**. A significant decrease in MDA levels after the treatment was observed in Group PN 392 (*p* = 0.033). Additionally, we found significantly lower levels of MDA after the treatment in Group PN 196 (*p* = 0.021), and Group PN 392 (*p* = 0.012), as compared to the negative control group. Level of serum MMP-9 significantly decreased in Group PN 196 (*p* = 0.032). After the treatment, MMP-9 levels were significantly lower in Group PN 196 (*p* = 0.021) and Group PN 392 (*p* = 0.012) as compared to the negative control group.

Effect of PN therapy on macrophages and endometriotic lesion

Macrophage counts and endometriosis lesion area observed after the treatment are presented in **Figure 1**. When compared to the negative control group, we found a significantly lower of macrophage counts after treatment in Groups PN 196 (*p* = 0.003), PN 392 (*p* = 0.005), and Dismeno (*p* = 0.003). No significant different of the lesion area between treated and untreated endometriotic rats. Histopathological images of the macrophage and endometriotic lesions are presented in **Figure 2**.

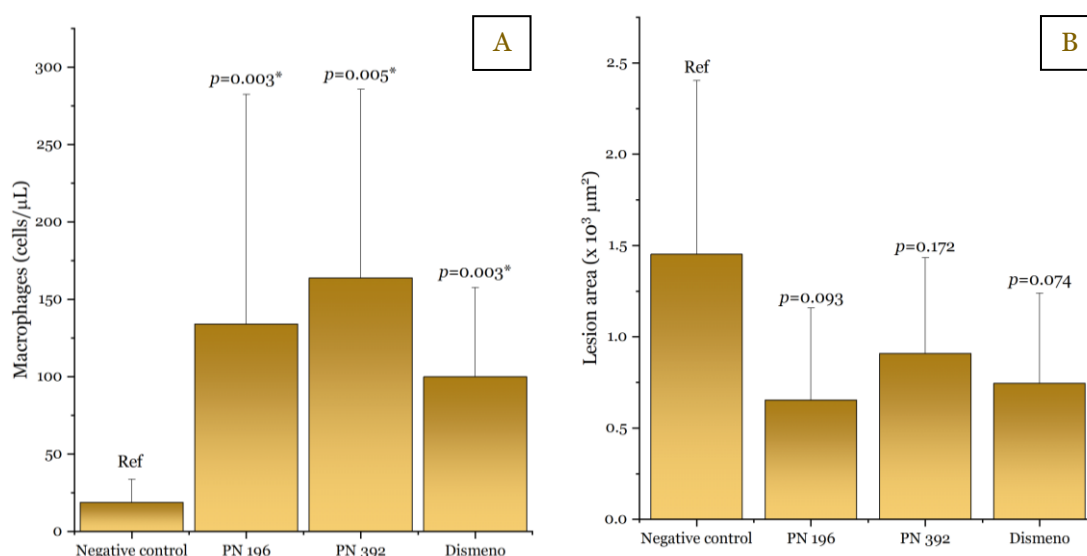

Figure 1. Macrophage counts (a) and lesion area (b) after the treatment. *Significant at *p* < 0.01 based on Mann-Whitney test.

Discussion

In the present study, we found that the *P. niruri* therapy could attenuate IL-1 β levels compared to negative control. A significant reduction of MDA was also observed following the treatment. The post-treatment MDA levels among PN-treated groups were found to be significantly lower than that of negative control. Moreover, we found that the *P. niruri* therapy is significantly more effective in improving MDA levels than the commercialized *P. macrocarpa* extract. Levels of

MMP-9 could be reversed by both the PN and commercial *P. macrocarpa* extracts. Previously, the ability of tannins and flavonoids deriving from *Phyllanthus* species showed excellent affinity for IL-1 β . Notably, niruriflavone and epigallocatechin had high docking scores of -50.23 and -50.16 kcal/mol, respectively, demonstrating their potential as alternative therapies for inhibiting IL-1 β [13]. Herbecetin isolated from *P. niruri* has been reported to inhibit the release of proinflammatory cytokines, including TNF- α and IL-1 β [11]. A previous study suggested that the strong antioxidant activity of PN extract was attributed to the presence of quercetin, epicatechin, and rutin contents [14]. *P. niruri*-derived (-)-epicatechin had been reported to reduce the MDA level along with antioxidant enzymes such as superoxide dismutase, catalase, glutathione peroxidase, and glutathione reductase [15]. In terms of its activity against MMP-9, it can be associated with the rich contents of gallic acid and quercetin, though other bioactive compounds might also take part in the activity [16]. The inhibition of MMP-9 by compounds from *Phyllanthus* spp. is reported to involve nuclear factor kappa B (NF- κ B), mitogen-activated protein kinases, and phosphatidylinositol 3-kinase/Akt pathways [16].

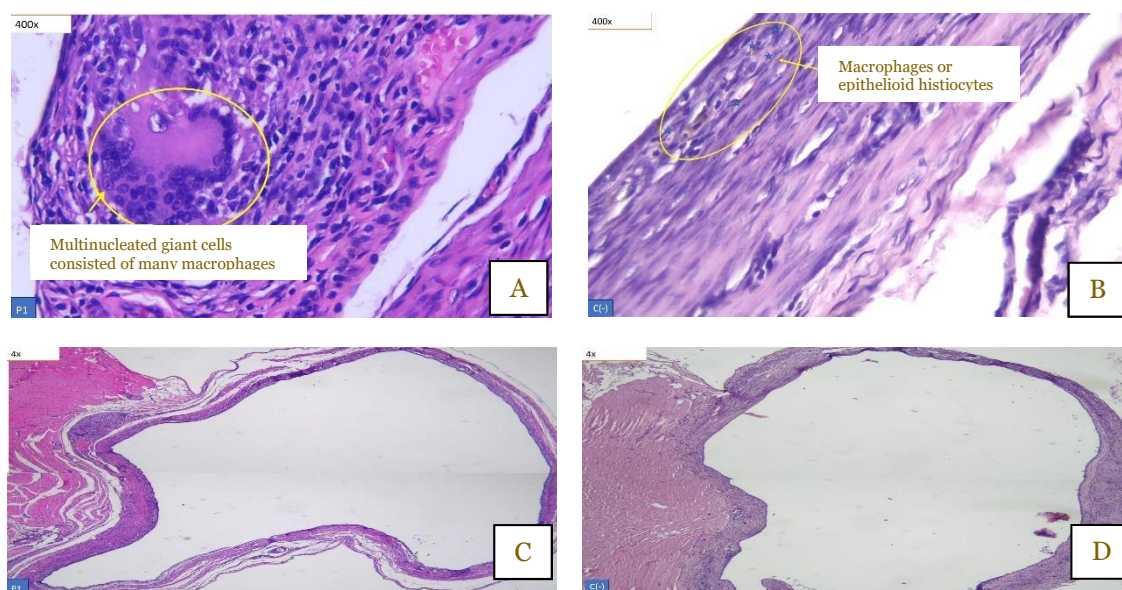

Figure 2. Photographed images of macrophages observed on a HE-stained slide from Group PN 392 (A) and negative control (B). Photographed images of lesion area observation on HE-stained slide from Group PN 392 (A) and negative control (B).

IL-1 β , MDA, and MMP-9 are considered as the promising therapeutical targets for endometriosis. The expression of IL-1 β has been widely associated with endometriosis pathomechanism involving inflammatory reaction [17]. Moreover, IL-1 β has a crucial role in the pathological processes of endometriosis. At the molecular level, IL-1 β can trigger inflammatory responses by activating NF- κ B as the primary regulator in the inflammatory response [18]. Previous studies reported a correlation between oxidative stress levels and the severity of endometriosis [19][20]. MDA is a biomarker for oxidative stress; thus, its decrease indicates the improvement of oxidative stress. As for MMP-9, the molecule has been suggested as the promising drug target, considering the crucial role of this proteolytic enzyme in the breakdown and remodeling of the extracellular matrix. Increased MMP-9 activity can lead to the degradation of the extracellular matrix around endometriosis lesions, thereby facilitating the invasion and spread of endometriosis cells into surrounding tissues [21][22]. In line with a previous study, PN extract was found to possess anti-angiogenic effect on breast cancer in BALB/c mice [23]. Another study showed that PN exhibits antimetastatic effect, including the reduction of MMP-9 expression [24].

Findings from the present study also indicated that therapy with *P. niruri* resulted in higher macrophage counts as compared to normal and negative control groups. As for the endometriotic lesions, the effect of *P. niruri* extract appeared to be subclinical. This finding is intriguing because an increased macrophage count has often been associated with the severity of endometriosis in several previous studies. However, in our study, the increase in macrophage

count was accompanied by improved biomarker, suggesting that the therapeutic effects of *P. niruri* might be more complex and not solely dependent on macrophage count, but also on the phenotype and function of these macrophages[3][26][27]. Previous studies have demonstrated that *P. niruri* extract enhanced the activity of the cytokine IFN- γ released by Th1 cells, leading to the activation of M1 macrophages and indicating inflammatory condition [28]. Additionally, other studies have shown that the combination of *P. niruri* and *C. roseus* extracts suppressed macrophage polarization to the M2-type, which possesses anti-inflammatory properties, while simultaneously promoting macrophage polarization to the M1-type, which has pro-inflammatory activity[10]. These findings suggests that the therapeutic effect of *Phyllanthus niruri* in endometriosis are complex and may involve modulation of macrophages function rather than simply reducing macrophage count. The examination aspect needs to be considered, given the results obtained from macrophage examination using Hematoxylin-Eosin (HE) staining. Better results may be obtained using immunohistochemistry examination.

The limitations of this study are worth considering in interpreting the findings. Firstly, this study solely utilized *P. niruri* crude extract, without compound isolation. It is possible that a more targeted approach, such as using isolated active compounds or specific fractions of the extract, could yield more favorable outcomes. Secondly, the study primarily relied on biomarker and histopathological analysis, which may not fully capture the complex mechanisms involved in endometriosis and the therapeutic effect of PN. Future study could incorporate molecular analyses, such as gene expression profiling or proteomic analysis, to elucidate the underlying pathways affected by *P. niruri* therapy. Additionally, this study cannot be generalized to humans since it used a rat model. Lastly, while the results are promising, long-term safety, and potential side effects of prolonged *P. niruri* administration should be thoroughly investigated in future research.

Conclusion

P. niruri extract could attenuate the inflammatory responses in the endometriosis rat model, as evidenced by decreased levels of IL-1 β and MMP-9. Moreover, the extract could reduce the oxidative stress, as indicated by decreased levels of MDA. Additionally, the extract was evident to decrease the extent of endometriosis lesions although it did not reduce macrophage quantity. For future studies, we recommend to conduct a more thorough observation using immunohistochemical analysis and evaluate phagocytic activity of the macrophages.

Ethics approval

The research ethical protocol was approved by the Medical and Health Research Ethics Committee Faculty of Medicine, Public Health and Nursing Universitas Gadjah Mada (KE/1606/12/2022).

Acknowledgments

Thanks to the LPDP (Indonesia Endowment Fund for Education) (KET-183/LPDP.4/2021) for the invaluable scholarship support during this study. We also appreciate Yayasan Aisyah Pringsewu's generous educational support at Universitas Sebelas Maret

Competing interests

No conflict of interest. All authors have read and agreed to the published version of the manuscript

Funding

This study received funding from Research grants of LPDP (Indonesia Endowment Fund for Education) (KET-183/LPDP.4/2021).

Underlying data

Derived data supporting the findings of this study are available from the corresponding author on request

How to cite

Eka T. Wulandari, Soetrisno Soetrisno, Bambang Purwanto, *et al.* Impacts of Phyllanthus niruri extract on biomarker levels, macrophage count, and lesion area in an endometriotic rat model. Narra J 2024; 4 (X): e[X] - [http://doi.org/10.52225/narra.v4i\[X\].\[X\]](http://doi.org/10.52225/narra.v4i[X].[X]).

References

- Leonardi M, Hicks C, El-Assaad F, El-Omar E, Condous G. Endometriosis and the microbiome: a systematic review. *BJOG An Int J Obstet Gynaecol* 2020;127(2):239–249. doi:10.1111/1471-0528.15916.
- Mori LP, Zaia V, Montagna E, Vilarino FL, Barbosa CP. Endometriosis in infertile women: an observational and comparative study of quality of life, anxiety, and depression. *BMC Womens Health* 2024;24(1):1–7. doi:10.1186/s12905-024-03080-5.
- Ding H, Xu H, Zhang T, Shi C. Identification and validation of M2 macrophage-related genes in endometriosis. *Heliyon* 2023;9(11):e22258. doi:10.1016/j.heliyon.2023.e22258.
- Amreen S, Kumar P, Gupta P, Rao P. Evaluation of oxidative stress and severity of endometriosis. *J Hum Reprod Sci* 2019;12(1):40–46. doi:10.4103/jhrs.JHRS_27_17.
- Yu J, Berga SL, Zou E, Schrepf AD, Clauw DJ, ... Taylor RN. Neurotrophins and Their Receptors, Novel Therapeutic Targets for Pelvic Pain in Endometriosis, Are Coordinately Regulated by IL-1 β via the JNK Signaling Pathway. *Am J Pathol* 2023;193(8):1046–1058. doi:10.1016/j.ajpath.2023.04.007.
- Zheng W, Cao L, Xu Z, Ma Y, Liang X. Anti-Angiogenic Alternative and Complementary Medicines for the Treatment of Endometriosis: A Review of Potential Molecular Mechanisms. *Evidence-Based Complement Altern Med* 2018;2018. doi:10.1155/2018/4128984.
- Wei XJ, Huang Y lin, Chen TQ, Yang XJ. Inhibitory effect of telocyte-induced M1 macrophages on endometriosis: Targeting angiogenesis and invasion. *Acta Histochem* 2023;125(8):152099. doi:10.1016/j.acthis.2023.152099.
- Mohammadian H, Sharifi R, Rezanezhad Amirdehi S, Taheri E, Babazadeh Bedoustani A. Matrix metalloproteinase MMP1 and MMP9 genes expression in breast cancer tissue. *Gene Reports* 2020;21(June):100906. doi:10.1016/j.genrep.2020.100906.
- Nisar MF, He J, Ahmed A, Yang Y, Li M, Wan C. Chemical components and biological activities of the genus phyllanthus: A review of the recent literature. *Molecules* 2018;23(10). doi:10.3390/molecules23102567.
- Putra WE, Mentari AMLS, Ratnasari D, Chairunniza D, Hidayatullah A, Rifai M. Immunosuppressive and Ameliorative Effects of Dietary Combined Herbs Extract of Curcuma zedoaria (Christm.) Roscoe and Phyllanthus niruri L. in DMBA-induced Breast Cancer Mouse Model. *Fabad J Pharm Sci* 2024;49(1):91–110. doi:10.55262/fabadeccacilik.1329094.
- Sedik AA, Hussein DT, Fathy K, Mowaad NA. Neuroprotective and cognitive enhancing effects of herbecetin against thioacetamide induced hepatic encephalopathy in rats via upregulation of AMPK and SIRT1 signaling pathways. *Sci Rep* 2024;14(1):61639. doi:10.1038/s41598-024-61639-6.
- do Amaral VF, Dal Lago EA, Kondo W, Souza LCG, Francisco JC. Development of an experimental model of endometriosis in rats. *Rev Col Bras Cir* 2009;36(3):250–255. doi:10.1590/s0100-69912009000300012.
- Chopade AR, Sayyad FJ, Pore Y V. Molecular docking studies of phytochemicals from the phyllanthus species as potential chronic pain modulators. *Sci Pharm* 2015;83(2):243–267. doi:10.3797/scipharm.1408-10.
- Rusmana D, Wahyudianingsih R, Elisabeth M, Balqis, Maesaroh, Widowati W. Antioxidant activity of Phyllanthus niruri extract, rutin and quercetin. *Indones Biomed J* 2017;9(2):84–90. doi:10.18585/inabj.v9i2.281.
- Shanmugam B, Shanmugam KR, Ravi S, Subbaiah GV, Ramakrishana C, ... Reddy KS. Exploratory studies of (-)-Epicatechin, a bioactive compound of Phyllanthus niruri, on the antioxidant enzymes and oxidative stress markers in D-galactosamine-induced hepatitis in rats: A study with reference to clinical prospective. *Pharmacogn Mag* 2017;13(49):S56–S62. doi:10.4103/0973-1296.203973.
- Harikrishnan H, Jantan I, Alagan A, Haque MA. Modulation of cell signaling pathways by Phyllanthus amarus and its major constituents: potential role in the prevention and treatment of inflammation and cancer. *Inflammopharmacology* 2020;28(1):1–18. doi:10.1007/s10787-019-00671-9.
- Machairiotis N, Vasilakaki S, Thomakos N. Inflammatory mediators and pain in endometriosis: A systematic review. *Biomedicines* 2021;9(1):1–18. doi:10.3390/biomedicines9010054.

18. Mitchell JP, Carmody RJ. NF- κ B and the Transcriptional Control of Inflammation. *Int Rev Cell Mol Biol* 2018;335:41–84. doi:10.1016/bs.ircmb.2017.07.007.
19. Scutiero G, Iannone P, Bernardi G, Bonaccorsi G, Spadaro S, ... Nappi L. Oxidative Stress and Endometriosis: A Systematic Review of the Literature. *Oxid Med Cell Longev* 2017;2017. doi:10.1155/2017/7265238.
20. Amini L, Chekini R, Nateghi MR, Haghani H, Jamialahmadi T, ... Sahebkar A. The Effect of Combined Vitamin C and Vitamin e Supplementation on Oxidative Stress Markers in Women with Endometriosis: A Randomized, Triple-Blind Placebo-Controlled Clinical Trial. *Pain Res Manag* 2021;2021. doi:10.1155/2021/5529741.
21. Ke, J.; Ye, J.; Li, M.; Zhu Z. The Role of Matrix Metalloproteinases in Endometriosis : A Potential Target 2021:1–16.
22. Tang YQ, Jaganath IB, Manikam R, Sekaran SD. Phyllanthus spp. Exerts Anti-Angiogenic and Anti-Metastatic Effects Through Inhibition on Matrix Metalloproteinase Enzymes. *Nutr Cancer* 2015;67(5):783–795. doi:10.1080/01635581.2015.1040518.
23. Ramadhani AH, Ahkam AH, Suharto AR. Suppression of hypoxia and inflammatory pathways by Phyllanthus niruri extract inhibits angiogenesis in DMBA-induced breast cancer mice 2021(April). doi:10.4103/1735-5362.310528.
24. Lee SH, Jaganath IB, Manikam R, Sekaran SD. Inhibition of Raf-MEK-ERK and Hypoxia pathways by Phyllanthus prevents metastasis in human lung (A549) cancer cell line. *BMC Complement Altern Med* 2013;13. doi:10.1186/1472-6882-13-271.
25. Hogg C, Horne AW, Greaves E. Endometriosis-associated macrophages: origin, phenotype, and function. *Front Endocrinol (Lausanne)* 2020.
26. Tremellen KP, Russell P. The distribution of immune cells and macrophages in the endometrium of women with recurrent reproductive failure. II: Adenomyosis and macrophages. *J Reprod Immunol* 2012;93(1):58–63. doi:10.1016/j.jri.2011.12.001.
27. Laganà AS, Salmeri FM, Ban Frangež H, Ghezzi F, Vrtačnik-Bokal E, Granese R. Evaluation of M1 and M2 macrophages in ovarian endometriomas from women affected by endometriosis at different stages of the disease. *Gynecol Endocrinol* 2020;36(5):441–444. doi:10.1080/09513590.2019.1683821.
28. Jantan I, Haque MA, Ilangkovan M, Arshad L. An insight into the modulatory effects and mechanisms of action of phyllanthus species and their bioactive metabolites on the immune system. *Front Pharmacol* 2019;10(JULY):1–19. doi:10.3389/fphar.2019.00878.